


PATIENT PRESENTING CLINICAL SIGNS

PATIENT Sarah Wahl
 History: Generally doing well. Splenectomy 2 years ago for mast cell neoplasia. UTI 7/22. IBD and constipation – prednisone and cisapride.

SPECIES Physical Examination: N/A.

Feline Urinalysis: N/A.

BREED CBC: N/A.

DSH Serum Biochemistry: N/A.

Radiographic Findings: N/A.

SEX

FS

ULTRASONOGRAPHIC EXAMINATION OF THE ABDOMEN
Age *Urinary System*

16 years Full urinary bladder with a normal thickness and appearance of the wall. Small amount of floating hyperechogenic sediment. No uroliths evident.

WEIGHT Normal trigone area, proximal urethra, and iliac blood vessels.

3.45 kg Normal iliac lymph nodes. Ureters not visualized.

INTERPRETED BY

Small kidneys (left 3.1 cm, right 2.7 cm) with increased echogenic appearance, loss of cortico-medullary differentiation, normal pelvis, and irregular capsule.

Remo Lobetti, BVSc,
 MMedVet (Med), PhD,
 Dipl. ECVIM

Reproductive System

N/A.

IMAGING PERFORMED BY
Adrenal Glands

Dr Sarah Barthelemy

Normal position, echogenic appearance, shape, and size.

HOSPITAL NAME
Spleen

Signal Hill Animal Clinic

Absent.

REFERRING VET
Liver

Dr Cumyn

Normal size, echogenic appearance, portal markings, and regular curvilinear capsule. No nodules or masses evident. Small gall bladder containing normal anechoic bile. Normal thickness and echogenic appearance of the gall bladder wall. Normal bile duct.

INVOICE
Gastrointestinal

303601

Normal appearance of the stomach, duodenum, ileo-cecal junction, and colon with no loss of layering, normal wall thickness (duodenum 0.2 cm) and peristaltic activity, and no distension of the lumen. Prominent hypoechogenic appearance of the mucosal layer of the small intestine with mild thickening (0.32 cm) but no loss of layering or distension of the lumen. Fecal material within the colon.

DATE

11/24/22



PATIENT *Pancreas*

Sarah Wahl Normal size (left 0.5 cm) with a hypoechogenic appearance, Regular capsule. Normal echogenic appearance of the mesentery and fat surrounding the pancreas.

SPECIES *Free Abdomen*

Feline No mesenteric lymphadenomegaly.
No ascites.

BREED

DSH

ULTRASONOGRAPHIC FINDINGS

SEX

FS

Primary Findings:

- Chronic kidney disease vs age-related renal changes.
- Chronic pancreatitis vs age-related renal changes.
- Enteropathy.

Age

16 years

Secondary Findings:

- Urinary bladder sediment.

WEIGHT

3.45 kg

INTERPRETATION OF THE FINDINGS & FURTHER RECOMMENDATIONS

INTERPRETED BY

Remo Lobetti, BVSc,
MMedVet (Med), PhD,
Dipl. ECVIM

The enteropathy is in line with diagnosis of inflammatory bowel disease.

Further assessment that could be considered would be urinalysis, renal function (urea, creatinine, SDMA), and fPL/PSL assay.

Specific therapy would be dependent on an etiological diagnosis.

IMAGING PERFORMED BY

Dr Sarah Barthelemy

HOSPITAL NAME

Signal Hill Animal Clinic

REFERRING VET

Dr Cumyn

INVOICE

303601

DATE

11/24/22



PATIENT

Sarah Wahl

SPECIES

Feline

BREED

DSH

SEX

FS

Age

16 years

WEIGHT

3.45 kg

INTERPRETED BY

Remo Lobetti, BVSc,
 MMedVet (Med), PhD,
 Dipl. ECVIM

IMAGING PERFORMED BY

Dr Sarah Barthelemy

HOSPITAL NAME

Signal Hill Animal Clinic

REFERRING VET

Dr Cumyn

INVOICE

303601

DATE

11/24/22

IMAGES

Left kidney



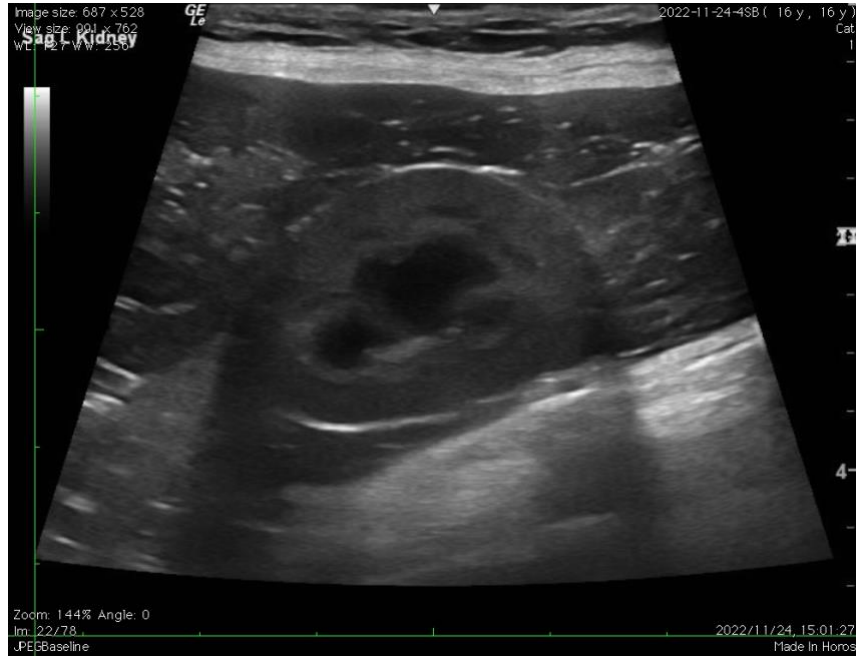

Small intestine





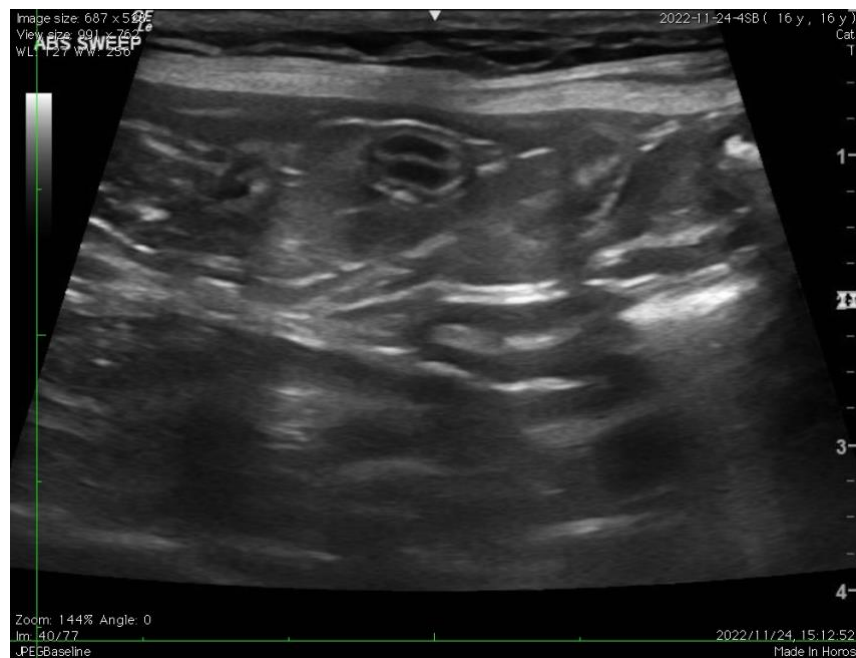

PATIENT Pancreas

Sarah Wahl

SPECIES

Feline

BREED

DSH

SEX

FS

Age

16 years

WEIGHT

3.45 kg



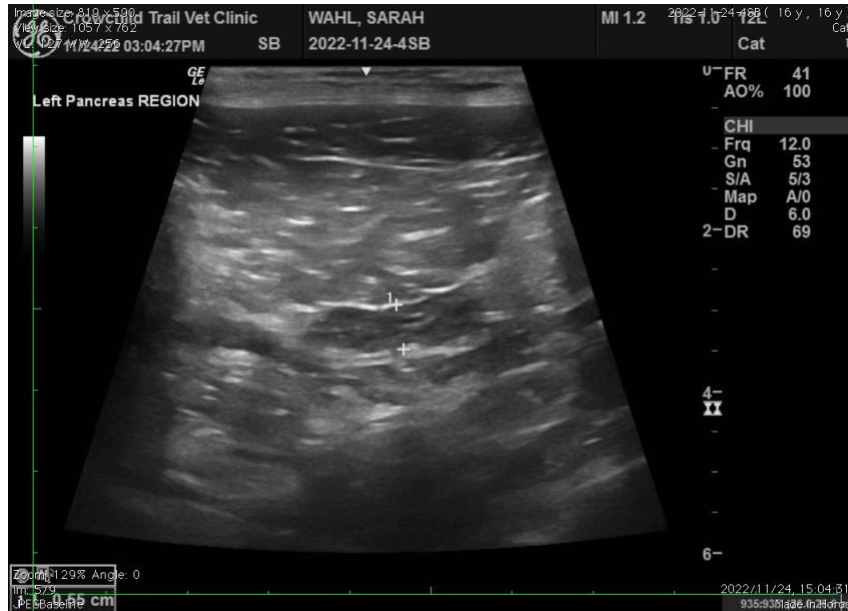

INTERPRETED BY

Remo Lobetti, BVSc,
 MMedVet (Med), PhD,
 Dipl. ECVIM

The information and recommendations provided are based on the images presented by the referring veterinarian. No evaluation can be communicated regarding pathology that was not visible in the image/video clips provided.

Thank you for this referral. If the clinical or image interpretation does not parallel your findings or if I can be of any further assistance, please contact me.

Remo Lobetti, BVSc, MMedVet (Med), PhD, Dipl. ECVIM (Internal Medicine)
rlobetti@mweb.co.za

IMAGING PERFORMED BY

Dr Sarah Barthelemy

HOSPITAL NAME

Signal Hill Animal Clinic

REFERRING VET

Dr Cumyn

INVOICE

303601

DATE

11/24/22